# LETTER TO THE EDITOR

# Preliminary analysis of immune-related markers in thymic carcinoid

Jiaqi Zhang<sup>1†</sup>, Chao Guo<sup>1†</sup>, Lei Liu<sup>1</sup>, Ke Zhao<sup>1</sup>, Mengxin Zhou<sup>1</sup>, Yeye Chen<sup>1\*</sup> and Shanqing Li<sup>1\*</sup>

# Abstract

The immune-related microenvironment of thymic carcinoid has rarely been reported. We analyzed the expression of PD-L1 and VISTA, and the distribution of CD4<sup>+</sup> T cells, CD8<sup>+</sup> T cells and CD68<sup>+</sup> macrophages in the thymic carcinoid by immunohistochemical staining, and showed the correlation between these markers and clinical survival, indicating the potential therapeutic prospects.

Keywords Thymic carcinoid, Immune-related microenvironment, PD-L1, VISTA

# Dear Editor,

Thymic carcinoid, especially atypical carcinoid, remains the most common of thymic neuroendocrine tumor, accounting for 2–5% of all thymic tumors [1]. The thymus itself plays an important role in the development of T lymphocytes. The co-stimulatory pathway of T cells, together with Programmed Death 1 (PD-1) and its ligand (PD-L), involves the formation of central and peripheral immune tolerance [2]. V-type immunoglobulin domaincontaining suppressor of T-cell activation (VISTA), a negative checkpoint regulator, showed significant homology with PD-L1 and PD-L2. As an alternative treatment for most advanced malignant tumors, immunotherapy showed scarce application in thymic tumors, the immune microenvironment of thymic tumor ,especially carcinoid, remains unclear.

<sup>†</sup>Jiaqi Zhang and Chao Guo contributed equally to this work.

\*Correspondence: Yeye Chen chenyeye@pumch.cn Shanqing Li

lishanqing@pumch.cn

In this study, 20 samples of thymic carcinoid (including 1 typical carcinoid and 19 atypical carcinoids) surgically resected from the Department of Thoracic Surgery, Peking Union Medical College Hospital were obtained and used to explore the expression of PD-L1 and VISTA, and the distribution of CD4<sup>+</sup> T cells, CD8<sup>+</sup> T cells and CD68<sup>+</sup> macrophages in the thymic carcinoid by immunohistochemical staining.

The median age at diagnosis of these patients was 41 (34-60) years old, and the median tumor diameter was 5.4 (2.2-9.7) cm. Five patients had ectopic adrenocorticotropic-hormone syndrome, and 3 patients were diagnosed as multiple endocrine neoplasia (type 1). Ki-67 index was reported in 19 patients, with a median value of 10% (3-15%). Nine cases exhibited the median nuclear divisions of 3/10 high power field (2-10/10 high power field). There were 7, 3, 7 and 3 cases in Masaoka-Koga stages I, II, III and IV, respectively. As of the follow-up date, 2 patients died and the rest survived.

The count of CD4<sup>+</sup>, CD8<sup>+</sup> and CD68<sup>+</sup> cells was 94 (21–340), 69 (23–475) and 75 (55–99) in each 20-fold field, respectively. Low- and high-expression groups were dichotomized by the median count of the immune cells. In terms of spatial distribution, CD4<sup>+</sup> and CT8<sup>+</sup> cells were mainly distributed in lymphocyte nests near tumor foci, while CD68<sup>+</sup> macrophages were mainly distributed in the tumor stroma (Fig. 1A).



© The Author(s) 2023. **Open Access** This article is licensed under a Creative Commons Attribution 4.0 International License, which permits use, sharing, adaptation, distribution and reproduction in any medium or format, as long as you give appropriate credit to the original author(s) and the source, provide a link to the Creative Commons licence, and indicate if changes were made. The images or other third party material in this article are included in the article's Creative Commons licence, unless indicated otherwise in a credit line to the material. If material is not included in the article's Creative Commons licence and your intended use is not permitted by statutory regulation or exceeds the permitted use, you will need to obtain permission directly from the copyright holder. To view a copy of this licence, visit http://creativecommons.org/ficenses/by/4.0/. The Creative Commons Public Domain Dedication waiver (http://creativecommons.org/publicdomain/zero/1.0/) applies to the data made available in this article, unless otherwise stated in a credit line to the data.



**Open Access** 

<sup>&</sup>lt;sup>1</sup> Department of Thoracic Surgery, Peking Union Medical College Hospital, Chinese Academy of Medical Sciences and Peking Union Medical College, Beijing 100730, China

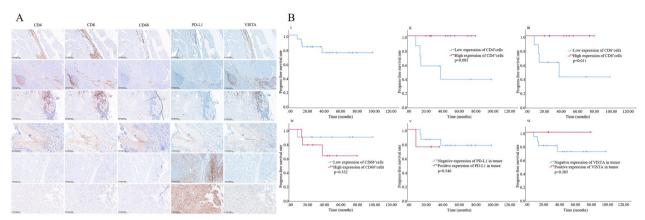

Fig. 1 Immune microenvironment detection and prognosis analysis of thymic carcinoid. A Staining results of 6 samples with both PD-L1 and VISTA expression. B PFS analysis of patients with thymic carcinoid

Positive PD-L1 expression (combined positive score  $\geq 1$ defined as positive expression) was presented in 8 cases (40%), of which 1 case was only expressed in tumor cells, 4 cases were only expressed in immune cells, and another 3 cases were expressed in both types. Positive VISTA expression (cell membrane or cytoplasmic staining of  $\geq$ 1%) was presented in 11 cases (55%), of which 8 cases were only expressed in immune cells, and 3 cases were expressed in tumor cells and immune cells. Six cases (30%) expressed both PD-L1 and VISTA, as showed in Fig. 1A. Morphological observation showed that when CD4, CD8 and CD68 were highly expressed, the positive expression of PD-L1 and CD68 showed fusion regions, and the expression of VISTA and CD4 or CD8 positive cells showed similar fusion regions. The same pattern can also be seen in specimens expressing PD-L1 or VISTA alone.

Progression free survival (PFS) curves were drawn for 18 patients with thymic carcinoid, excluding 2 patients without definitive progression time (Fig. 1Bi). Univariate analysis showed that high-expression of CD4<sup>+</sup> T cells (Fig. 1Bii, p = 0.005) or CD8<sup>+</sup> T cells (Fig. 1Biii, p = 0.011) was significantly correlated with longer PFS. Highexpression of CD68<sup>+</sup> was seen to be prone to potentially shorter PFS (Fig. 1Biv, p = 0.332). Positive expression of PD-L1 (Fig. 1Bv, p=0.546) or negative expression of VISTA (Fig. 1Bvi, p = 0.385) was correlated with shorter PFS. Although statistically differences have not yet been reached, it can be clearly seen from the survival curves between the two groups that the two curves have shown obvious separation, and the long-term survival status was stable. Perhaps due to the small sample size, the statistical difference still needs to be further explored. Liu et al. [3] showed that CD8 score may be negatively correlated with bone metastasis, and PD-L1 negative tumors were prone to lymph node metastasis.

In this study, morphological analysis of immunohistochemical results among different immune-related markers was conducted, and it was found that PD-L1 and CD68 showed a trend of co-expression. The PFS analysis results above showed that positive expression of PD-L1 in tumor and enrichment of CD68<sup>+</sup> cells had a synergistic effect on patients' PFS. The co-expression of PD-L1 with CD8 or CD68 has been thought to be associated with the efficacy of PD-1 inhibitors combined with chemotherapy in advanced non-small cell lung cancer [4].

The results similarly showed that VISTA had the same spatial distribution trend as CD4<sup>+</sup> or CD8<sup>+</sup> immune cells. Moreover, the results of PFS analysis showed that positive expression of VISTA in tumor and CD4<sup>+</sup>/CD8<sup>+</sup> cells had the same influence on PFS. Previous studies [5] showed that VISTA was mainly co-expressed with CD68 in esophageal adenocarcinoma, while in the subgroup of tumor infiltrating lymphocytes, VISTA was mostly co-expressed with CD4 and was associated with long-term survival.

Above all, we investigated the expression and distribution of immune-related markers in the tumor microenvironment, suggesting the potential theoretical feasibility of immunotherapy in thymic carcinoid. By regulating immune checkpoints, the tumor-killing activity of immune cells could be mobilized, which may be a potential target of immunotherapy for thymic carcinoid in the future.

#### Abbreviations

- PD-L1 Programmed death 1
- VISTA V-type immunoglobulin domain-containing suppressor of T-cell activation
- PFS Progression free survival

### Acknowledgements

The authors thank the patients for their contribution in this study and Dr. Dachun Zhao for the interpretation of pathological findings.

# Author contributions

JZ and CG analyzed and interpreted the patient data. JZ and MZ performed the immunohistochemical staining. LL provided and summarized the clinical data. JZ and CG shared the major contributor in writing the manuscript. YC and SL supported study and provided the conceptualization and guidance throughout the research. All authors read and approved the final manuscript.

#### Funding

This study was financially supported by the National High Level Hospital Clinical Research Funding (2022-PUMCH-B-012).

## Availability of data and materials

The datasets used during the current study are available from the corresponding author on reasonable request.

## Declarations

## Ethics approval and consent to participate

This study was approved by The Institutional Review Board of Peking Union Medical College Hospital (K3002).

#### **Consent for publication**

The article does not contain any person's identifiable data.

#### **Competing interests**

The authors declare no conflicts of interest. Part of this study would be presented in the dissertation of Dr. Jiaqi Zhang for the Degree of Doctor of Medicine.

Received: 18 November 2023 Accepted: 21 November 2023 Published online: 09 December 2023

#### References

- WHO Classification of Tumours Editorial Board. Thoracic tumours (WHO classification of tumours series), vol. 5. 5th ed. Lyon: International Agency for Research on Cancer; 2021. p. 389. https://publications.iarc.fr/595.
- Francisco LM, Sage PT, Sharpe AH. The PD-1 pathway in tolerance and autoimmunity. Immunol Rev. 2010;236(1):219–42.
- Liu M, Hu W, Zhang Y, et al. Clinical implications of immune checkpoint markers and immune infiltrates in patients with thymic neuroendocrine neoplasms. Front Oncol. 2022;12:917743.
- Wu F, Jiang T, Chen G. Multiplexed imaging of tumor immune microenvironmental markers in locally advanced or metastatic non-small-cell Lung cancer characterizes the features of response to PD-1 blockade plus chemotherapy. Cancer Commun. 2022;42(12):1331–46.
- Loeser H, Kraemer M, Gebauer F. The expression of the immune checkpoint regulator VISTA correlates with improved overall survival in pT1/2 tumor stages in esophageal adenocarcinoma. Oncoimmunology. 2019;8(5):e1581546.

# **Publisher's Note**

Springer Nature remains neutral with regard to jurisdictional claims in published maps and institutional affiliations.

# Page 3 of 3

## Ready to submit your research? Choose BMC and benefit from:

- fast, convenient online submission
- thorough peer review by experienced researchers in your field
- rapid publication on acceptance
- support for research data, including large and complex data types
- gold Open Access which fosters wider collaboration and increased citations
- maximum visibility for your research: over 100M website views per year

#### At BMC, research is always in progress.

Learn more biomedcentral.com/submissions

