RESEARCH



Open Access

Immunohistochemical analysis of the expression of MAGE-A and NY-ESO-1 cancer/testis antigens in diffuse large B-cell testicular lymphoma

Tvrtko Hudolin^{1*}, Zeljko Kastelan¹, Ivana Ilic², Katarina Levarda-Hudolin³, Nikolina Basic-Jukic⁴, Malte Rieken⁵, Giulio C Spagnoli⁵, Antonio Juretic⁶ and Chantal Mengus⁵

Abstract

Background: Primary testicular lymphoma (PTL) is a rare and lethal disease. The most common histological subtype is diffuse large B-cell lymphoma (DLBCL). Standard treatments are frequently ineffective. Thus, the development of novel forms of therapy is urgently required. Specific immunotherapy generating immune responses directed against antigen predominantly expressed by cancer cells such as cancer-testis antigens (CTA) may provide a valid alternative treatment for patients bearing PTL, alone or in combination with current therapies.

Methods: Three monoclonal antibodies (mAbs), 77B recognizing MAGE-A1, 57B recognizing an epitope shared by multiple MAGE-A CTA (multi-MAGE-A specific) and D8.38 recognizing NY-ESO-1/LAGE-1 were used for immunohistochemical staining of 27 PTL, including 24 DLBCL.

Results: Expression of MAGE-A1 was infrequently detectable in DLBCL specimens (12.50%), whereas multi-MAGE-A and NY-ESO-1/LAGE-1 specific reagents stained the cytoplasms of tumor cells in DLBCL specimens with higher frequencies (54.17% and 37.50%, respectively) with different expression levels.

Conclusions: These results suggest that MAGE-A and NY-ESO-1/LAGE-1, possibly in combination with other CTA, might be used as targets for specific immunotherapy in DLBCL.

Keywords: Primary testicular lymphoma, DLBCL, Cancer/testis antigens, MAGE-A, NY-ESO-1, Immunotherapy

Background

Primary testicular lymphoma (PTL) is an uncommon and deadly disease accounting for 3-9% of testicular neoplasms [1]. It is mainly a disease of elderly [1], since it is the most common testicular malignancy in men aged over 60 years [2]. Even though bilateral disease also exists, the usual presentation is a painless unilateral enlargement of testis [3]. The pathological diagnosis is mostly obtained after orchiectomy and subsequent histologic examination of the tissue specimen [4]. A majority of patients presents with localized stage I and II PTL[1]. The most common histological subtype of PTL is diffuse large B-cell lymphoma (DLBCL) [5-7]. Other histological subtypes are follicular, plasmocytoma, lymphoblastic and Burkitt's like lymphoma [2,8,9].

* Correspondence: tvrtkohudolin@gmail.com

Primary testicular DLBCL is a very aggressive malignancy with a poor outcome, and most patients experience relapse within the first 2 years [10]. Standard treatments, especially for limited disease, are controversial [6]. Results of first-line treatment based on orchiectomy and including a variety of chemotherapy protocols such as R-CHOP (Rituximab – cyclophosphamide hydroxydaunorubicin oncovin prednisone) and/or radiation [10] remain poor[11]. In addition, due to the low incidence of the disease, there is an obvious lack of prospective studies [12]. Consequently, the development of innovative treatment options is required.

Active specific tumour immunotherapy generating immune responses directed against antigens predominantly expressed by cancer cells may provide a valid alternative treatment for patients bearing PTL, alone or in combination with current therapies.



© 2013 Hudolin et al.; licensee BioMed Central Ltd. This is an Open Access article distributed under the terms of the Creative Commons Attribution License (http://creativecommons.org/licenses/by/2.0), which permits unrestricted use, distribution, and reproduction in any medium, provided the original work is properly cited.

¹Department of Urology, Zagreb University Hospital Center, Zagreb, Croatia Full list of author information is available at the end of the article

Cancer/testis antigens (CTA) are a category of tumorassociated antigens expressed in a restricted number of healthy tissues such as testicular germ cells, thymus and placenta [13,14], as well as in a large variety of tumors of unrelated histological origin including lymphoma [15]. Because of this expression pattern and of their capability to induce humoral and cellular immune responses, they are considered as relevant targets in cancer immunotherapy [16].

Most probably because of low incidence, the expression of CTA in PTL was not investigated so far. In the present study, we have evaluated by immunohistochemistry (IHC) the expression of different CTA members in PTL. Our results demonstrate that MAGE-A and

Table 1 CTA protein expression in PTL subtypes

NY-ESO-1/LAGE-1 expression is detectable in the cytoplasm of tumor cells from DLBCL specimens. These results suggest that these antigens might be potentially used as novel targets for specific immunotherapy.

Methods

Tissue samples

We investigated a consecutive series of 24 samples from patients diagnosed for DLBCL at the Department of Urology of the University Hospital of Zagreb (Croatia), of the Clinical Hospital Center of Rijeka (Croatia), of the Clinical Hospitals of Split and Osijek (Croatia) from 1998 to 2008. In addition, 3 samples from patients diagnosed for follicular lymphoma (FL), small lymphocytic

Patients	Histological subtype	MAGE-A1(77B mAb)			Multi-MAGE-A(57B mAb)			NY-ESO-1(D8.38 mAb)		
		% of positive tumor cells	Staining score	Staining intensity	% of positive tumor cells	Staining score	Staining intensity	% of positive tumor cells	Staining score	Staining intensity
1	FL	0	0	0	90	3	2	80	3	1
2	SLL	0	0	0	0	0	0	0	0	0
3	B-LBL	0	0	0	100	3	1	0	0	0
4	DLBCL	0	0	0	0	0	0	10	2	1
5	DLBCL	0	0	0	0	0	0	0	0	0
6	DLBCL	0	0	0	0	0	0	0	0	0
7	DLBCL	100	3	2	0	0	0	0	0	0
8	DLBCL	0	0	0	0	0	0	0	0	0
9	DLBCL	0	0	0	0	0	0	0	0	0
10	DLBCL	0	0	0	0	0	0	0	0	0
11	DLBCL	80	3	2	0	0	0	0	0	0
12	DLBCL	0	0	0	0	0	0	100	3	1
13	DLBCL	10	2	1	0	0	0	0	0	0
14	DLBCL	0	0	0	100	3	2	100	3	2
15	DLBCL	0	0	0	100	3	3	100	3	2
16	DLBCL	0	0	0	100	3	2	100	3	2
17	DLBCL	0	0	0	100	3	2	0	0	0
18	DLBCL	0	0	0	100	3	1	0	0	0
19	DLBCL	0	0	0	100	3	2	100	3	3
20	DLBCL	0	0	0	70	3	1	90	3	1
21	DLBCL	0	0	0	100	3	2	100	3	2
22	DLBCL	0	0	0	100	3	3	0	0	0
23	DLBCL	0	0	0	100	3	2	100	3	1
24	DLBCL	0	0	0	90	3	1	0	0	0
25	DLBCL	0	0	0	80	3	2	0	0	0
26	DLBCL	0	0	0	0	0	0	0	0	0
27	DLBCL	0	0	0	100	3	1	0	0	0

DLBCL (Diffuse Large B-cell Lymphoma), FL (Follicular Lymphoma), SLL (Small Lymphocytic Lymphoma), B-LBL (B-Lymphoblastic Lymphoma). Staining score (percentage of positive tumor cell): 0 (negative), 1 (<10%), 2 (10–50%), 3 (>50%). Staining intensity: 0 (negative), 1 (weak), 2 (moderate intensity), 3 (strong intensity).

lymphoma (SLL) and B-lymphoblastic lymphoma (B-LBL) were also analyzed. Patients underwent conventional orchiectomy and the testis tissue samples were processed for histology as described below.

The study was conducted in accordance with the Declaration of Helsinki and approved by the ethical committee of the University Hospital Center of Zagreb ($N^{\circ}8.1-09/67-2$).

Identification of testicular lymphomas subtypes

IHC was performed using routine diagnostic methods [17]. Briefly, testicular tumor tissues obtained after orchiectomy were formalin-fixed, embedded in paraffin and cut into 4 µm thick sections. Haematoxylin and eosin (HE) staining was used to evaluate morphology. Different lymphoma subtypes were identified by IHC, based on the expression of CD20 (clone L26, 1:50 dilution, Dako, Denmark), CD3 (clone F7.2.38, 1:50 dilution, Dako, Denmark), CD10 (clone 56C6, 1:50, dilution Novocastra, UK), Bcl-6 (clone PG-B6p, 1:10 dilution, Dako, Denmark), CD5 (clone 4C7, 1:50 dilution, Novocastra, UK), Cyclin D1 (clone SP4, 1:25 dilution, Lab Vision/Neomarkers, Thermo Scientific, Fremont, CA), Terminal deoxynucleotidyl transferase (TdT, polyclonal, 1:10 dilution, Dako, Denmark)) and Bcl-2 (clone 124, 1:50 dilution, Dako, Denmark) using avidin-biotin method.

All samples were screened for the presence of tumors by experienced pathologist in the Clinical Hospital Center Zagreb and classified according to the World Health Organization (WHO) criteria.

Immunohistochemistry

Formalin-fixed paraffin embedded PTL sections were stained with MAGE-A1 specific mAb 77B[18], with multi-MAGE-A specific mAb 57B [19] generated by using recombinant MAGE-A3 as immunogen and recognizing an epitope common to highly homologous MAGE-A3 and MAGE-A4, but also to MAGE-A1, -A2-, A6 and -A12 molecules, and with NY-ESO-1/LAGE-1 specific mAb D8.38 [20]. Monoclonal antibodies were used in the form of undiluted hybridoma supernatants.

Briefly, deparaffinized sections were incubated in citrate buffer (10 mmol/L, pH 6.0), washed with phosphate-buffered saline (PBS) buffer (pH 7.2). Endogenous peroxidase activity was blocked by treatment with Peroxidase-Blocking Solution Dako REAL[™] (Dako, Denmark) in accordance to the instructions from the producers. Slides were washed with PBS buffer and incubated for 90 minutes with 77B, 57B, or D8.38 mAbs undiluted supernatants at room temperature. After PBS wash, slides were labeled with streptavidin biotin reagents (Universal Dako LSAB[®], Dako, Denmark) and washed. Dako Liquid Dab+ Substrate-chromogen system (Dako, Denmark) was added to the slides before one wash in distilled water. Nuclei were counterstained using

Page 3 of 6

Dako REAL[™] Hematoxylin (Dako, Denmark). Slides were finally washed again with water, dehydrated with alcohol (96%) and cleared with xylene. Melanomas and testicular tissues expressing CTAs were used as positive controls throughout the study, and healthy skin tissue and unstained tumor cells served as the negative control.

Samples were then classified based on semi-quantitative 0-3 staining score if the expression of CTAs was detectable in <10% of tumor cells (score 1), in 10–50% of tumor cells (score 2), or in >50% of tumor cells (score 3). Score 0 was attributed to negative samples.

Results

Histological profiles of the patients

Testis tissue sections from twenty-seven adult male initially referred to urologist for swelling of the testis and undergoing orchiectomy for PTL from 1998 to 2008 were investigated. According to WHO histological

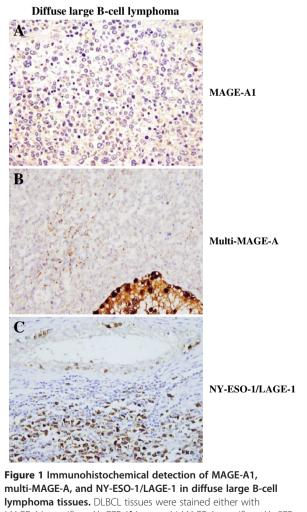

lymphoma tissues. DLBCL tissues were stained either with MAGE-A1 specific mAb 77B (**A**.), or multi-MAGE-A specific mAb 57B (**B**.) or with NY-ESO-1/LAGE-1 specific mAb D8.38 (**C**). Representative staining displaying positivity for these CTA are shown. classification (Table 1.), of all the patients involved, 24 of 27 had DLBCL, 1 had a follicullar lymphoma (FL), 1 had a small lymphocytic lymphoma (SLL) and 1 had a B-lymphoblastic lymphoma (B-LBL).

Due to the multi-institutional nature of this study and the long time frame of the study (10 years), age, Ann Arbor tumor stage and local invasion status were not available.

Immunohistochemical detection of CTA in DLBCL tissues

In order to define if CTA might be relevant targets for specific immunotherapy in DLBCL, we investigated the expression level of MAGE-A1 protein by IHC on paraffin embedded DLBCL tissues sections using MAGE-A1 specific mAb 77B [18]. MAGE-A1 was detectable in 3 of 24 (12.50%) DLBCL specimens (Table 1). As shown in Figure 1A, MAGE-A1 had a clear cytoplasmic location, as already described in melanoma cell line MZ-2 [18]. Staining intensity was weak in 1 and moderate in 2 tumor specimens (Table 1). As shown in Table 1, in one sample, 10–50% of tumours cells were MAGE-A1 positive, whereas in the other two over 50% of tumor cells showed evidence of positive staining.

We concomitantly evaluated multi-MAGE-A specific staining by using 57B mAb [19]. Positive tumor cells were detectable in 13 of 24 (54.17%) DLBCL specimens (Table 1) with a clear cytoplasmic reaction (Figure 1B). Staining intensity was weak in 4, moderate in 7 and strong in 2 specimens (Table 1). Staining score (Table 1), showed that more than 50% of tumor cells (range: 70–100%, Table 1) were MAGE-A positive.

In parallel, we evaluated the expression of NY-ESO-1/ LAGE-1, a CTA known to be expressed notably in testicular carcinomas [20], using the previously described NY-ESO-1/LAGE-1 specific mAb D8.38 [20]. As shown in Table 1 and Figure 1C, NY-ESO-1/LAGE-1 protein was detectable in the cytoplasm of tumor cells from 9 of 24 (37.50%) DLBCL samples. Staining intensity was weak in 4, moderate in 4 and strong in 1 tumor specimens (Table 1). As shown in Table 1, except for one DLBCL tissue displaying only 10% of NY-ESO-1/LAGE-1 positive tumor cells, all of DLBCL tissues positive for this antigens showed more than 50% of positive tumor cells (range: 90–100%, Table 1).

As expected, CTA specific staining was occasionally detectable simultaneously in neoplastic cells and in normal spermatogonia (Figure 1.).

Interestingly, the FL was positive for multi-MAGE-A staining and NY-ESO-1/LAGE-1 and negative for MAGE-A1 expression. The B-LBL was positive for multi-MAGE-A but not for MAGE-A1 or NY-ESO-1/LAGE-1 expression, whereas the SLL was negative for all CTA under investigation.

Co-expression of MAGE-A and NY-ESO-1/LAGE-1 CTA in DLBCL tissues

Co-expression of NY-ESO-1/LAGE-1 CTA and MAGE-A members might result of particular interest for the design of multi-antigen vaccines. Prompted by this consideration, we evaluated the expression of NY-ESO-1/ LAGE-1 as associated with MAGE-A CTA expression in DLBCL tissues. As shown in Figure 2 and Table 1, 18 of 24 (75.00%) DLBCL specimens showed evidence of positive staining following incubation with at least one of the mAbs under investigation and 7 of 24 (29.17%) positivity to at least two reagents could be observed (Figure 2).

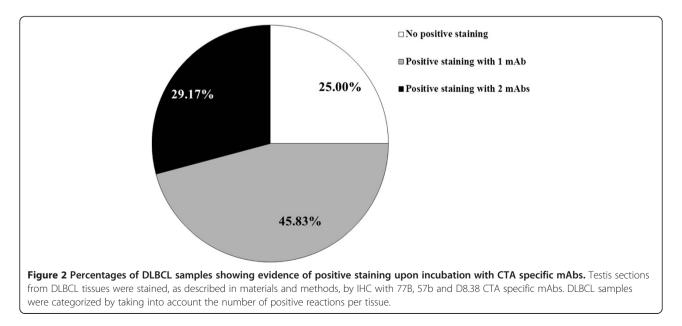

Discussion

Diffuse large B-cell lymphoma (DLBCL) is an infrequent malignancy of the testis [1]. Despite orchiectomy and the administration of aggressive chemotherapy such as R-CHOP, the prognosis is very poor [10]. Therefore, the development of novel treatments is urgently required.

CTA exhibit a restricted normal tissue expression and a widespread expression in tumors of different histological origin. Therefore, CTA may serve as targets for anti-cancer active specific immunotherapy [16]. To date, several CTA families have been identified including MAGE-A and NY-ESO-1/LAGE-1[21]. CTA expression has previously been detected in Reed-Sternberg cells [22]. Furthermore, non-Hodgkin lymphomas [23] and in particular cutaneous lymphomas were also found to express CTA [24]. Most recently, MAGE-A3 gene expression in peripheral blood has been suggested to represent an useful marker for the follow-up of patients with non-Hodgkin lymphoma undergoing chemotherapy [25]. Nevertheless, due to rareness of the disease, nothing is known about CTA expression in DLBCL so far.

In this study, taking advantage of the availability of specific mAbs allowing the identification of CTA-expressing cells in paraffin embedded clinical specimens [18-20], we investigated the expression of MAGE-A and NY-ESO-1/LAGE-1 at the protein level in DLBCL tissues.

Here, we report for the first time CTA expression in diffuse large B-cell lymphoma. In particular, multi-MAGE-A and NY-ESO-1/LAGE-1 specific staining is detectable in the cytoplasm of tumor cells, in more than half and in more than one third of DLBCL samples, respectively. This finding is of particular interest because of the co-existence within the same tissue of healthy cells of the germinal lineage and of neoplastic lymphoma cells. In addition, our results reveal that one third of DLBCL specimens are positive for both MAGE-A and NY-ESO-1 CTA, suggesting that design of multi-antigen vaccines might be of relevance for DLBCL treatment.

Conclusions

Our work indicates that MAGE-A and NY-ESO-1/ LAGE-1 antigens, possibly in combination with other CTA, might represent a realistic therapeutic option in this rare disease.

Abbreviations

B-LBL: B-lymphoblastic lymphoma; CTA: Cancer/testis antigen; DLBCL: Diffuse large B-cell lymphoma; FL: Follicular lymphoma; IHC: Immunohistochemistry; LAGE-1: L antigen family member-1; mAb: Monoclonal antibody; MAGE-A: Melanoma antigen-A; NY-ESO-1: New York eosophageal squamous cell carcinoma-1; PTL: Primary testicular lymphoma; R-CHOP: Rituximab – cyclophosphamide hydroxydaunorubicin oncovin prednisone; SLL: Small lymphocytic lymphoma; WHO: World Health Organization.

Competing interests

The authors declare that they have no competing interests.

Authors' contributions

TH conceived the study, and acquired samples and data. ZK participated to the coordination of the study and participated to immunohistological staining and data interpretation. Il carried out the immunohistochemical staining, the morphological analysis, and the scoring of the sections. KL-H critically revised the manuscript. MR made substantial contributions to the interpretation of data. NB-J participated in the interpretation of data. GCS generated the antibodies, contributed to conception and design of the study. CM drafted the manuscript. AJ participated in the design of the study. CM drafted the manuscript and figures, participated to the design of the study. and analysed the data. All authors read and approved the final manuscript.

Acknowledgements

The authors are grateful to Elke Schultz-Thater for her scientific and technical expertise.

Author details

¹Department of Urology, Zagreb University Hospital Center, Zagreb, Croatia. ²Department of Pathology, Zagreb University Hospital Center, Zagreb, Croatia. ³Department of Prosthetic Dentistry, School of dental medicine, Zagreb University Hospital Center, Zagreb, Croatia. ⁴Department of Dyalisis, Zagreb University Hospital Center, Zagreb, Croatia. ⁵Departments of Surgery and Biomedicine, Basel University Hospital, Basel, Switzerland. ⁶Department of Oncology, Zagreb University Hospital Center, Zagreb, Croatia.

Received: 11 February 2013 Accepted: 13 May 2013 Published: 16 May 2013

References

- Zucca E, Conconi A, Mughal TI, Sarris AH, Seymour JF, Vitolo U, Klasa R, Ozsahin M, Mead GM, Gianni MA, Cortelazzo S, Ferreri AJ, Ambrosetti A, Martelli M, Thieblemont C, Moreno HG, Pinotti G, Martinelli G, Mozzana R, Grisanti S, Provencio M, Balzarotti M, Laveder F, Oltean G, Callea V, Roy P, Cavalli F, Gospodarowicz MK: Patterns of outcome and prognostic factors in primary large-cell lymphoma of the testis in a survey by the International Extranodal Lymphoma Study Group. J Clin Oncol 2003, 21:20–27.
- Lagrange JL, Ramaioli A, Theodore CH, Terrier-Lacombe MJ, Beckendorf V, Biron P, Chevreau CH, Chinet-Charrot P, Dumont J, Delobel-Deroide A, D'Anjou J, Chassagne C, Parache RM, Karsenty JM, Mercier J, Droz JP: Non-Hodgkin's lymphoma of the testis: a retrospective study of 84 patients treated in the French anticancer centres. Ann Oncol 2001, 12:1313–1319.
- Zucca E, Roggero E, Bertoni F, Cavalli F: Primary extranodal non-Hodgkin's lymphomas. Part 1: Gastrointestinal, cutaneous and genitourinary lymphomas. Ann Oncol 1997, 8:727–737.
- Doll DC, Weiss RB: Malignant lymphoma of the testis. Am J Med 1986, 81:515–524.
- Hasselblom S, Ridell B, Wedel H, Norrby K, Sender BM, Ekman T: Testicular lymphoma-a retrospective, population-based, clinical and immunohistochemical study. Acta Oncol 2004, 43:758–765.
- Shahab N, Doll DC: Testicular lymphoma. Semin Oncol 1999, 26:259–269.
- Tondini C, Ferreri AJ, Siracusano L, Valagussa P, Giardini R, Rampinelli I, Bonadonna G: Diffuse large-cell lymphoma of the testis. J Clin Oncol 1999, 17:2854–2858.
- Ferry JA, Harris NL, Young RH, Coen J, Zietman A, Scully RE: Malignant lymphoma of the testis, epididymis, and spermatic cord. A clinicopathologic study of 69 cases with immunophenotypic analysis. *Am J Surg Pathol* 1994, 18:376–390.
- Moertel CL, Watterson J, McCormick SR, Simonton SC: Follicular large cell lymphoma of the testis in a child. *Cancer* 1995, 75:1182–1186.
- Vitolo U, Ferreri AJ, Zucca E: Primary testicular lymphoma. Crit Rev Oncol Hematol 2008, 65:183–189.
- Touroutoglou N, Dimopoulos MA, Younes A, Hess M, Pugh W, Cox J, Cabanillas F, Sarris AH: Testicular lymphoma: late relapses and poor outcome despite doxorubicin-based therapy. J Clin Oncol 1995, 13:1361–1367.
- Aviles A, Neri N, Huerta-Guzman J, Perez F, Fernandez R: Testicular lymphoma: organ-specific treatment did not improve outcome. Oncology 2004, 67:211–214.

- 13. Boon T, Coulie PG, Van den Eynde B: Tumor antigens recognized by T cells. *Immunol Today* 1997, 18:267–268.
- Scanlan MJ, Gure AO, Jungbluth AA, Old LJ, Chen YT: Cancer/testis antigens: an expanding family of targets for cancer immunotherapy. *Immunol Rev* 2002, 188:22–32.
- Zendman AJ, Ruiter DJ, Van Muijen GN: Cancer/testis-associated genes: identification, expression profile, and putative function. *J Cell Physiol* 2003, 194:272–288.
- Boon T, Old LJ: Cancer Tumor antigens. Curr Opin Immunol 1997, 9:681–683.
- 17. Horne MJ, Adeniran AJ: Primary diffuse large B-cell lymphoma of the testis. Arch Pathol Lab Med 2011, 135:1363–1367.
- Schultz-Thater E, Juretic A, Dellabona P, Luscher U, Siegrist W, Harder F, Heberer M, Zuber M, Spagnoli GC: MAGE-1 gene product is a cytoplasmic protein. Int J Cancer 1994, 59:435–439.
- Kocher T, Schultz-Thater E, Gudat F, Schaefer C, Casorati G, Juretic A, Willimann T, Harder F, Heberer M, Spagnoli GC: Identification and intracellular location of MAGE-3 gene product. *Cancer Res* 1995, 55:2236–2239.
- Bolli M, Schultz-Thater E, Zajac P, Guller U, Feder C, Sanguedolce F, Carafa V, Terracciano L, Hudolin T, Spagnoli GC, Tornillo L: NY-ESO-1/LAGE-1 coexpression with MAGE-A cancer/testis antigens: a tissue microarray study. Int J Cancer 2005, 115:960–966.
- Simpson AJ, Caballero OL, Jungbluth A, Chen YT, Old LJ: Cancer/testis antigens, gametogenesis and cancer. Nat Rev Cancer 2005, 5:615–625.
- Chambost H, Van BN, Brasseur F, Godelaine D, Xerri L, Landi SJ, Theate I, Plumas J, Spagnoli GC, Michel G, Coulie PG, Olive D: Expression of gene MAGE-A4 in Reed-Sternberg cells. *Blood* 2000, 95:3530–3533.
- Xie X, Wacker HH, Huang S, Regitz E, Preuss KD, Romeike B, Parwaresch R, Tiemann M, Pfreundschuh M: Differential expression of cancer testis genes in histological subtypes of non-Hodgkin's lymphomas. *Clin Cancer Res* 2003, 9:167–173.
- 24. Haffner AC, Tassis A, Zepter K, Storz M, Tureci O, Burg G, Nestle FO: Expression of cancer/testis antigens in cutaneous T cell lymphomas. Int J Cancer 2002, 97:668–670.
- Han MH, Eom HS, Park WS, Yun T, Park S, Kim HJ, Jeon CH, Kong SY: Detection of circulating lymphoma cells in patients with non-Hodgkin lymphoma using MAGE-A3 gene expression in peripheral blood. *Leuk Res* 2010, 34:1127–1131.

doi:10.1186/1479-5876-11-123

Cite this article as: Hudolin *et al.*: Immunohistochemical analysis of the expression of MAGE-A and NY-ESO-1 cancer/testis antigens in diffuse large B-cell testicular lymphoma. *Journal of Translational Medicine* 2013 11:123.

Submit your next manuscript to BioMed Central and take full advantage of:

- Convenient online submission
- Thorough peer review
- No space constraints or color figure charges
- Immediate publication on acceptance
- Inclusion in PubMed, CAS, Scopus and Google Scholar
- Research which is freely available for redistribution

) BioMed Central

Submit your manuscript at www.biomedcentral.com/submit